# Endoscopic Management of Congenital Esophageal Defects and Associated Comorbidities



Jessica L. Yasuda, мD<sup>a</sup>, Michael A. Manfredi, мD<sup>b,\*</sup>

#### **KEYWORDS**

- Esophageal atresia Congenital esophageal stricture Dilation Surveillance
- Esophagitis

#### **KEY POINTS**

- Esophageal atresia patients are at risk for multiple comorbid pathologies, which may be identified and treated endoscopically.
- Dilation is the cornerstone of endoscopic management of anastomotic and congenital esophageal strictures.
- The endoscopic toolbox for management of refractory strictures includes intralesional steroid injection, stenting, and endoscopic incisional therapy.
- Endoscopic approaches for recurrent tracheoesophageal fistula have been described with mixed results.
- Routine endoscopic surveillance for mucosal pathology is critical in patients with esophageal atresia.

#### INTRODUCTION

Congenital esophageal defects are rare, medically complex problems. The endoscopist plays a critical role in the surveillance and treatment of these complex disorders. This review focuses on esophageal atresia (EA) and congenital esophageal strictures (CESs) and, in particular, the endoscopic management of comorbidities related to these conditions, including anastomotic strictures, tracheoesophageal fistulas (TEFs), esophageal perforations, and esophagitis surveillance. Practical aspects of endoscopic techniques for stricture management are reviewed, including dilation,

Gastrointest Endoscopy Clin N Am 33 (2023) 341–361 https://doi.org/10.1016/j.giec.2022.11.005 1052-5157/23/© 2022 Elsevier Inc. All rights reserved.

giendo.theclinics.com

<sup>&</sup>lt;sup>a</sup> Division of Gastroenterology, Hepatology and Nutrition, Boston Children's Hospital, 300 Longwood Avenue, Boston, MA 02115, USA; <sup>b</sup> Division of Gastroenterology, Hepatology and Nutrition, Children's Hospital of Philadelphia, 3401 Civic Center Boulevard, Philadelphia, PA 19104, USA

<sup>\*</sup> Corresponding author.

E-mail address: manfredim@chop.edu

intralesional steroid injection (ISI), stenting, and endoscopic incisional therapy. Endoscopic surveillance for mucosal pathology is essential in this population, as patients are at high risk of esophagitis and its late complications such as Barrett's esophagus.

# **ESOPHAGEAL ATRESIA**

EA with or without TEF is the most common congenital anomaly of the esophagus. The overall incidence of EA/TEF ranges from one in every 2500 to 4500 live birth.<sup>1</sup> The first successful EA/TEF repair was performed by Dr Cameron Height in 1941.<sup>2</sup> Survival rates for patients with EA, with or without TEF, have improved greatly over the past two decades with technical advances in surgery and critical care medicine. The most recent survival rates have ranged from 91% to 97%.<sup>3–6</sup> The survival rates for infants born full-term with no associated congenital anomalies have been reported to approach 100%.<sup>3,7</sup> Although survival rates are quite high, patients with EA may deal with significant comorbidities postoperatively, both in the immediate postoperative period and later in life (**Box 1**). In this review, the authors focus on the endoscopic management and surveillance for some of these comorbidities.

## Tracheoesophageal Fistula

Most children with EA are also born with an associated TEF. TEFs are typically surgically addressed in infancy. In some cases, congenital fistulas—especially proximal fistulas—may be missed during the initial surgical repair of EA and persist. In addition, recurrence after initial surgical division has been described in up to 10% of cases,<sup>8</sup> and acquired fistulas may occur after surgical leaks or perforations. TEFs can be difficult to diagnose and require a high index of suspicion, often requiring combinations of diagnostic modalities (eg, fluoroscopy, upper endoscopy, bronchoscopy) to detect them. For the gastroenterologist, a recently described method using capnography in an intubated patient while performing esophagoscopic insufflation with carbon dioxide can provide an additional method of identifying the presence of a TEF during upper endoscopy.<sup>9</sup>

There has been interest in endoscopic treatment of recurrent TEFs to potentially spare a patient the potential morbidity of an additional surgery. Various esophagoscopic and bronchoscopic methods for managing TEF have been described in case reports and case series, typically involving mechanical (eg, brushing), chemical (eg, polidocanol, aethoxysklerol), or thermal (eg, diathermy, laser) disruption of the fistula epithelium; application of an occlusive substance into the fistula tract (eg, fibrin adhesive, tissue adhesive); or both.<sup>10–13</sup> The bronchoscopic approach is more commonly reported. This approach may take advantage of additional stability offered by the use of rigid instruments and technically more straightforward access into the fistula tract, as typically TEFs have a downward angle of takeoff from the trachea toward the esophagus. Reported pooled success rates of endoscopic TEF closure attempts are 60%, requiring a mean of 2.1 endoscopic procedures, with low morbidity reported.<sup>12,13</sup> However, possible reporting bias in the literature may be inflating this statistic and in practice the durable success of endoscopic TEF closure is highly variable.

# CONGENITAL ESOPHAGEAL STRICTURE

CESs are rare congenital anomalies of the esophagus, affecting approximately one in 25,000 to 50,000 live births.<sup>14</sup> CES may be present in isolation or in association with other anomalies of the esophagus, particularly EA.<sup>15–17</sup>

Three subtypes of CES include tracheobronchial remnants (TBR), fibromuscular thickening, or membranous webs and are differentiated by histopathological and

anatomical configuration differences.<sup>18</sup> Response to endoscopic therapy (in particular, dilations) is felt by some practitioners to depend on the subtype, with TBR potentially more refractory to dilations.<sup>15,18–22</sup> Endoscopic ultrasound has been reported as an emerging tool for noninvasive subtype differentiation, though the ultrasonographic appearances in these reports are descriptively incongruous with each other (eg, cartilage reported as either hypo- and hyperechoic, depending on the report).<sup>23–25</sup> Additional study of endoscopic ultrasound with definitively histopathological correlation would be helpful in making ultrasound a more robust diagnostic tool in CES, though unlikely given its rarity as a condition.

# Special Considerations for Management of Congenital Esophageal Stricture

Management of CES is often first attempted via endoscopic therapy for all subtypes, with surgical intervention reserved for refractory cases.<sup>17-19,21,22,26,27</sup> Dilation is considered first line, though potentially insufficient to produce durable response. Perforation rates for dilation of CES are high, reported anywhere from 9% to 44.4%.<sup>15,19</sup> Endoscopic electrocautery incisional therapy (EIT), in which electrocautery is used to incise the congenital stricture in a selective fashion to create controlled weak points in the thickened stricture tissue, in combination with stenting and conventional dilation, has been described to allow for successful endoscopic therapy and avoidance of surgery.<sup>28</sup> However, EIT is also high risk for perforation and should only be performed when the endoscopist is prepared to manage perforation with either endoscopic vacuum-assisted closure (EVAC) or with experienced surgical backup.<sup>29-33</sup> Surgical intervention with myotomy, stricture resection, or in some cases esophageal replacement may ultimately be necessary. Patients undergoing surgical intervention must be monitored and treated for symptoms of anastomotic stricture, which may occur in over half of surgically managed CES patients.14,20

#### ENDOSCOPIC MANAGEMENT OF COMORBIDITIES RELATED TO ESOPHAGEAL ATRESIA AND CONGENITAL ESOPHAGEAL STRICTURE Esophageal Anastomotic Strictures

Surgical repair of congenital esophageal defects may be complicated by subsequent development of esophageal anastomotic stricture. The following sections describe the clinical presentation and endoscopic methods of treating anastomotic stricture.

# Pathophysiology and incidence

Surgical creation of an esophageal anastomosis results in a wound, which heals by the natural process of granulation and scar tissue formation. During the tissue remodeling phase of wound healing, fibroblasts promote wound contraction.<sup>34</sup> Tissue contraction of open wounds is beneficial in order to close the injury; however, wound contraction in the setting of a circular end-to-end anastomosis creates narrowing. Therefore, it is quite common to see a degree of narrowing at the site of the esophageal anastomosis after EA repair (Fig. 1).

The reported incidence of anastomotic stricture after EA repair has varied in case series from as low as 9% to as high as 80%.<sup>35–40</sup> There are several factors implicated in the pathogenesis of anastomotic strictures, including creation of the esophageal anastomosis under excessive tension, ischemia at the ends of the esophageal pouches, creation of the anastomosis with two suture layers, use of silk suture material, anastomotic leak, esophageal gap length greater than 4 cm (long gap EA), and postoperative gastroesophageal reflux.<sup>3,36,41,42</sup>

# Box 1Significant comorbidities associated with surgically repaired esophageal atresiaEsophageal strictureEsophageal leak or perforationAnastomosis dehiscenceRecurrent tracheoesophageal fistulaGastroesophageal reflux diseaseDysphagiaEsophageal dysmotilityAspirationPeptic esophagitisEosinophilic esophagitisBarrett's esophagusEsophageal cancer

# Presentation

When a swallowed food bolus becomes too large to pass through the narrowed portion of the esophagus, symptoms of dysphagia will occur. Although a lumen size does not always correlate with symptoms,<sup>43</sup> esophageal lumen size at which dysphagia tends to occur in pediatric patients have been proposed based on expert opinion (Table 1).<sup>44</sup> Typical symptoms of an esophageal stricture include feeding difficulties, coughing and choking during feeds, food impaction, and regurgitation of undigested material. In younger children, apnea may be a presenting symptom as well as feeding refusal. If a patient with EA develops any of these symptoms, they should undergo a contrast fluoroscopy study and/or endoscopy to evaluate for a possible

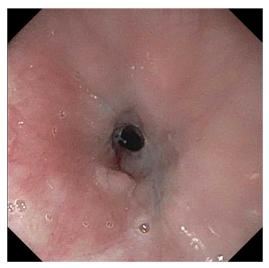

Fig. 1. An esophageal stricture visualized during upper endoscopy.

Downloaded for Anonymous User (n/a) at Harvard University from ClinicalKey.com by Elsevier on January 06, 2024. For personal use only. No other uses without permission. Copyright ©2024. Elsevier Inc. All rights reserved.

Table 1 Proposed age-based minimum esophageal lumen diameters	
Age	Esophageal Lumen Diameter (mm)
Less than 9 mo	8
9 to 23 mo	10
24 mo to 5 y	12
Greater than 6 y	14

stricture. An esophageal stricture, therefore, is defined as an intrinsic luminal narrowing that leads to the patient becoming clinically symptomatic.<sup>45</sup> A complex esophageal stricture is defined in adult patients as having one or more of the following characteristics: length  $\geq$ 2 cm, angulated, irregular surface, diameter  $\leq$ 10 mm and the presence of diverticulum.<sup>46</sup>

#### Treatment

#### Dilation

The cornerstone of esophageal stricture treatment is dilation. The goal of esophageal dilation is to increase the luminal diameter of the esophagus while also improving dysphagia symptoms. This is achieved through circumferential stretching and splitting of the scar tissue within the stricture.<sup>47,48</sup> Even though there are many dilation techniques and a variety of available equipment, they fall into two main categories: mechanical (bougie or push-type) dilators or balloon-based dilators.

#### Mechanical (bougie) dilation

The basic technique of mechanical dilation involves the passage of a bougie dilator across the stricture (Fig. 2). This results in both longitudinal shearing force and radial force on the strictured area. The goal of mechanical dilation is to pass serial bougie dilators of incremental size across the stricture site. Although fluoroscopy is frequently recommended to confirm correct positioning as the bougie dilator is passed across the stricture, it is not mandatory in short strictures. It is generally recommended to use fluoroscopy in strictures longer than 1 cm and/or strictures that are angulated.

There are several different types of bougie-based dilators, the most common of which are guidewire-based. Presuming the wire position is checked frequently (using fluoroscopy or a fixed external landmark), this helps ensure the dilator will pass

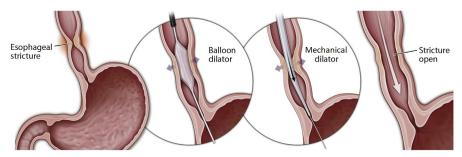

**Fig. 2.** A mechanical (bougie) dilator exerts a longitudinal and radial force, dilating the stricture proximal to distal, whereas a balloon dilator exerts a radial force delivered simultaneously across the entire stricture. (*Adapted from* Adler DG, Siddiqui AA. Endoscopic management of esophageal strictures. Gastrointest Endosc. 2017;86(1):35-43.)

correctly through the stricture. These dilators are tapered, cylindrical solid tubes made of polyvinyl chloride with a central channel to accommodate a guidewire.<sup>49</sup> These dilating tubes have varying lengths of tapering at the tip and also have radiopaque markers to permit fluoroscopic guidance (eg, Savary-Gilliard dilators, American Dilators, and SafeGuide). There are also non-guidewire mechanical dilators that are tungsten weighted to allow for gravity assistance when the patient is in a seated position. The two commonly used non-guidewire bougie dilators are Hurst and Maloney dilators.<sup>49</sup>

Another type of mechanical dilator is Tucker dilators, which are small, tapered silicone bougies with loops on each end. A string is attached to the loops to allow for the dilator to be pulled antegrade or retrograde across strictures. These dilators, therefore, require the patient to have a gastrostomy. Tucker dilators can remain inside the patient for periodic serial dilations.

Mechanical bougie dilation is a tactile technique.<sup>37,45,50</sup> As the bougie is advanced across the stricture site, a degree of resistance should be appreciated by the operator. The object is to feel, and then overcome, the resistance across the strictured area. Once moderate resistance is encountered with the bougie dilator, it is generally recommended passing no greater than three consecutive dilators in increments of 1 mm in a single session for a total of 3 mm. This approach, known as the "rule of 3," is a well-established approach for mechanical dilation.<sup>51</sup> Strict adherence to the rule is not always necessary and there may be occasions that one may dilate larger than 3 mm in a single session. Two studies, one adult and one pediatric, have shown that nonadherence to the "rule of 3" was not associated with increased adverse events.<sup>52–54</sup>

#### **Balloon dilation**

Balloons deliver equal radial force across the entire length of the stricture (see Fig. 2). They are designed to pass through the endoscope channel with or without a guidewire. Most commonly, they are 5 cm in length and 6 to 20 mm in diameter (some are multidiameter with increasing pressures). Through-the-scope (TTS) dilation allows the endoscopist to directly visualize the stricture during and immediately after the dilation. However, TTS balloon dilation requires the use of an adult gastroscope with a minimum working channel diameter of 2.8 mm, which is difficult to use in younger infants under 10 kg.

In smaller patients, the balloon can be passed over a guidewire under fluoroscopic guidance. This technique is performed by passing a 0.035-mm guidewire across the stricture through the endoscope working channel, followed by a wire exchange under fluoroscopy, leaving the wire in place as the scope is removed. The balloon is then passed over the wire and positioned across the stricture under fluoroscopic guidance.

When possible, TTS balloon dilation should be performed as it can provide direct visualization of the tissue during and immediately following the dilation and permit monitoring of the degree of developing mucosal disruption. It also allows the endoscopist to minimize fluoroscopy time as balloon placement can be done by endoscopic view. However, a balloon should not be passed blindly through a stricture if the scope cannot traverse the stricture beforehand and instead a wire should be used to prevent unintentional perforation from the tip of the dilator.

Dilating balloons expand by the injection of liquid (eg, water, radiopaque contrast) under pressure using a handheld inflation device. A manometer on the device will measure the fluid pressure in the balloon to allow for accurate radial expansion force.<sup>49</sup> Balloon dilators are either designed to inflate to a single target diameter or

to allow for sequential inflation to multiple sizes (typically three incremental diameters per balloon, depending on the pressure delivered into the balloon).

The basic approach to balloon dilation is to first estimate the size of the stricture. This can be done by performing an intraoperative contrast esophagogram immediately before dilation to estimate stricture diameter, length, and possible underlying contraindicative pathology (eg, TEF or preexisting esophageal leak). To guide decision-making in regard to balloon size, further assessment of stricture size can be estimated by using a visual reference such as the biopsy forceps of known dimensions as a measurement tool and/or by estimating size based on the outer diameter of the endoscope and ability of the endoscope to pass the stricture.

Once the size is estimated, the "rule of 3" can similarly be applied to balloon dilators by choosing a balloon that will increase in size by increments of 1 mm in a single session for a total of 3 mm above the originally estimated stricture size. A recent pediatric study found that dilating up to 5 mm above the stricture diameter did not increase the risk of perforation compared with dilating only to 3 mm.<sup>53</sup> This study points out that these rules are meant as a guide rather than a replacement for clinical judgment based on inspection of the stricture post-dilation. It is important to carefully inspect the tissue in between dilations, and in situations, where the endoscopist notes an unsatisfactory response to standard dilation increments with no evidence of perforation, there is now precedent to support dilating further if indicated.

Before dilation, the balloon is advanced across the stricture either with endoscopic and/or fluoroscopic guidance. Ideally, the balloon should be positioned so that the middle of the balloon is centered across the stricture. Balloons are available with or without a wire. Our recommended approach is to have a wire passed across the stricture and typically into the stomach. The goal of the wire is to make certain that the tip of the balloon remains within the lumen of the esophagus, as the tip of the balloon is sharp, and it is possible for the tip to dissect through the esophageal wall if blindly passed without a guidewire.

Once the balloon is properly positioned, the balloon is inflated to the desired size. The optimal inflation time has not been established. Balloon inflation times of 30 to 60 seconds are generally accepted.<sup>47</sup> A randomized study of patients with strictures who underwent dilation using different balloon inflation times showed no significant difference in dilation effectiveness based on inflation time.<sup>55</sup> Therefore, it seems that the act of inflation, which tears the scar tissue, is more important than the duration of the balloon is inflated.

The use of fluoroscopy during balloon dilation is helpful. In the setting of a complex stricture, fluoroscopy is useful in advancing the wire and balloon safely across the stricture. In addition, inflating the balloon with contrast will allow the endoscopist to see if the stricture is being effectively dilated. It is useful to see the appearance of the stricture forming a waist around the balloon and the subsequent obliteration of a waist as the balloon is further inflated (**Fig. 3**). It is a practice of these authors to use fluoroscopy with our esophageal balloon-based stricture dilations. In addition, there is an added benefit of using fluoroscopy to conduct a post-dilation contrast study to evaluate for a post-dilation esophageal leak or perforation.

#### Comparative studies of mechanical and balloon dilation

There is little data comparing bougie (mechanical dilators) versus balloon dilators in both the pediatric and adult literature. In adult studies, there has been no significant difference in safety or efficacy between wire-guided bougie dilation and balloon dilation.<sup>56–58</sup> Pediatric studies show mixed results, although they are limited by small sample sizes. There have been two pediatric studies that favored balloon dilation over

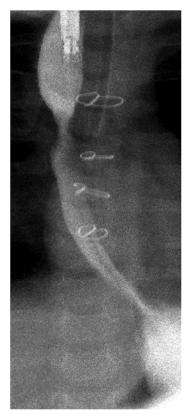

Fig. 3. An esophageal stricture visualized with fluoroscopy.

bougie in both safety and efficacy, whereas a third study only evaluated safety and found no difference between both groups.<sup>59–61</sup> Although further investigation is needed, the authors recommend based on the existing literature that the provider should use the technique with which they are most comfortable and experienced when performing a dilation. Wire-guided bougie dilation is generally recommend over non-wire-guided push bougie dilators in complex strictures due to higher rates of esophageal perforation without wire guidance.<sup>46</sup>

# **Refractory Strictures and Adjunct Treatments**

Refractory strictures are defined in adults as a failure to remediate the stricture successfully up to diameter of 14 mm over five sessions at 2-week intervals as well as maintaining a satisfactory diameter for 4 weeks once the desired diameter has been achieved.<sup>62</sup> A modification for pediatrics has been suggested by the current authors, whereby a refractory stricture is defined as the inability to remediate the esophageal lumen with five dilatations performed within 5 months to the desired size for age.<sup>45</sup> Alternatively, a North American and European Societies of Pediatric Gastroenterology, Hepatology and Nutrition EA guideline report based on expert opinion defined three or more clinically relevant stricture relapses as a recurrent stricture.<sup>50</sup> There is a need for consensus around the definitions of refractory stricture to help standardize study outcomes and accurately evaluate the efficacy of different therapies.<sup>63</sup> Regardless of the definition, once a stricture becomes refractory to esophageal dilation, there are several treatment therapies

available as adjuncts to dilation therapy that should be considered before surgical resection.

#### Intralesional steroid injection

ISIs are typically used in conjunction with dilation to facilitate larger post-dilation esophageal stricture diameter. The proposed mechanism of ISI in the treatment of esophageal strictures is to locally inhibit the inflammatory response that promotes collagen formation and scarring within a stricture.<sup>64</sup> Triamcinolone acetonide 40 and 10 mg/mL is commonly used. The authors prefer 10 mg/mL concentration as the 40 mg/mL is viscous and typically needs to be diluted before injection; dilution is not necessary with the 10 mg/mL concentration. ISI is administered via a sclerotherapy needle in 0.1 to 0.2 mL aliquots. Four quadrant injections are common; however, if the scar tissue is uneven a preponderance of steroid can be injected into targeted scar tissue areas. The dose of triamcinolone acetonide used is 1 to 2 mg/kg per dose, up to a maximum dose of 80 mg in adults. ISI may be injected before or after dilation therapy.

The efficacy of ISI in peptic strictures was demonstrated in a randomized doubleblind placebo controlled trial in which patients received four quadrant injections of 0.5 mL of triamcinolone acetate (40 mg per mL) for total of 80 mg or a sham.<sup>65</sup> Two of 15 (13%, 95% CI 4%-38%) patients in the steroid group and 9 of 15 (60%, 95% CI 36%–80%) in the sham group required repeat dilation (P = 0.021).<sup>65</sup> There have been multiple studies that have shown the benefit of ISI in reducing recurrent stricture formation in other types of strictures. However, most reports are small uncontrolled studies evaluating strictures of diverse etiology.<sup>66–69</sup> In a multicenter double-blind placebo control trial involving 60 patients with benign esophagogastric anastomotic strictures, the authors reported no statistically significant decrease in frequency of repeat dilations with a median number of two dilations (range, 1-7) performed in the corticosteroid group compared with three dilations (range, 1-9) in the control group (P = 0.36).<sup>70</sup> A pediatric retrospective study evaluating 158 patients with anastomotic strictures showed that ISI combined with dilation was well tolerated with no increased incidence of perforation, and statistically significant improvement in stricture diameter was observed when compared with dilation alone. In addition, this study showed that the effectiveness of ISI injections appeared to peak at three injections, with no significant gains in diameter beyond three injection sessions.<sup>71</sup>

Potential complications of ISI include adrenal suppression. Therefore, some authors suggest surveillance for adrenal suppression.<sup>37</sup> However, this is currently not standard of care. In addition, there have been reports of increased Candida esophagitis.<sup>70</sup> Last, there has been one report of intralesional steroids contributing to the spontaneous rupture of a right aortic arch presumably secondary to the steroids weakening the arterial wall.<sup>37</sup>

#### Mitomycin C

Mitomycin C is an antineoplastic agent that disrupts base pairing of DNA molecules, inhibits fibroblast proliferation, and reduces fibroblastic collagen synthesis by inhibiting DNA-dependent RNA synthesis. It also induces apoptosis at higher doses by suppressing cellular proliferation during the late G1 and S phases.<sup>72</sup> It has been proposed as an adjunct treatment to manage esophageal strictures. Mitomycin C has been mainly placed topically in the literature; however, there are also reports of injection of mitomycin C.<sup>73</sup> There have been numerous described methods of topically placing mitomycin C, such as soaking pledgets or cotton swabs and placing them topically on the stricture area, dripping mitomycin C via an injection needle onto the affected area, or using a spray catheter.<sup>73–76</sup> The concentration of mitomycin C used in these studies is also variable, ranging from 0.004 to 1 mg/mL.<sup>77</sup>

The efficacy of mitomycin C has been a controversial topic in patients with EA. A recent study reported a 71% success rate in EA patients with the majority of them being type C, with success defined *a priori* as any reduction in the number of dilations over the same period from before to after the application.<sup>78</sup> This is in stark contrast to another study on EA patients that showed a 27% success rate with no significant difference in dilations compared with historical controls.<sup>79</sup> The lack of standardized definitions of refractory strictures and treatment success may contribute to different outcomes. In addition, the timing of treatment early or late in the course of dilations may also be a factor. Mitomycin C has been shown to be effective in some prospective studies looking at strictures secondary to caustic ingestion.<sup>80–82</sup> However, a recent meta-analysis looking at the efficacy of mitomycin C in caustic strictures did not show a statistical difference in the overall number of dilations in treatment and nontreatment groups.<sup>83</sup>

There is a hypothetical risk of secondary malignancy with mitomycin C, so this must be taken into account and should be discussed with the patient and caregivers before use.<sup>84</sup> There have been reports of de novo gastric metaplasia around the areas of the anastomosis in two of the six cases that received topical mitomycin C.<sup>84</sup> Therefore, long-term follow-up with esophageal biopsies at the site of mitomycin C application should be recommended.

#### Esophageal stents

The rationale for stenting strictures, in theory, seems sound. By applying dilation forces to the esophagus for prolonged periods of time, stenting may reduce the risk of recurrent stricture formation and thus may be an alternative treatment option to serial esophageal stricture dilations. The first externally removable stents were self-expandable plastic stents. These have largely been replaced by fully covered self-expandable metal stents (FCSEMSs). These stents are composed of a memory shape metal nitinol (an alloy of nickel and titanium) and are available in various diameters and lengths. Esophageal FCSEMSs are designed for adult patients and thus are too large for the majority of pediatric patients. For most children, either biliary or airway FCSEMSs can be used in the pediatric esophagus.

Stent deployment requires the use of radiography to ensure proper placement. Many experts suggest that vascular imaging should be done before stenting to look for an aberrant right subclavian artery as this may increase risk of complication.<sup>37,85</sup> Each stent has their own unique deployment mechanism that separates the stent from the housing sheath. As FCSEMS have a degree of foreshortening during deployment, the placement should be done under fluoroscopy in order to reposition the stent in real time, whereas it is deploying.

The utility of stent treatment for esophageal strictures is unclear. The success of esophageal stenting in the pediatric literature is also variable with rates ranging from 0 to 86% success.<sup>86–89</sup> A pooled analysis of seven pediatric studies with a total of 69 patients with esophageal strictures of multiple etiologies reported a pooled success rate of 52%.<sup>90</sup> A single-center pediatric study looking at 49 esophageal strictures secondary to EA reported clinical success in 41% of patients.<sup>91</sup> Patients whose procedures were successful underwent a median of 0.5 dilations (Interquartile range [IQR] 0, 1) during follow-up period, which was a median duration of 5 years (IQR 2–6). This study found the greatest predictor of stent success was the degree of re-stricturing seen at the time of follow-up endoscopy performed at a median of 2 weeks after stent removal, with shrinkage of the stricture  $\geq 4$  mm from the starting stent diameter

predicting endoscopic treatment failure.<sup>91</sup> Although the utility of stenting to treat strictures is still debatable, it may serve as a bridge to surgery.<sup>92</sup>

Esophageal stenting has been associated with numerous adverse events, including life-threating events such as bleeding, perforation, and erosion into the vascular system or airway. There has also been reported mortality secondary to esophageal stenting.<sup>85</sup> Additional adverse events include stent migration, tracheal compression, gastroesophageal reflux, aspiration pneumonia, and new esophageal stricture development due to the edges of the stent or ischemia secondary to overly aggressive stent diameter selection.<sup>91,93</sup>

#### Endoscopic electrocautery incisional therapy

EIT is a technique based on understanding that not all strictures are symmetrical. Many strictures, particularly anastomotic strictures, are asymmetric with areas of varying degrees of scar tissue. Thickened scar tissue may have the appearance of bands or shelves of tissue. Dilation alone in an asymmetric stricture tends to tear the stricture at areas of thinner scar tissue, and thus may lead to a less effective dilation. EIT is a technique that involves applying electrocautery via a needle knife to make small incisions into the scar tissue at its thickest areas to create preferential weak points (Fig. 4). Once the incisions are made, a balloon dilation can then be performed to preferentially dilate the areas that were weakened by the incisions. This technique tends to be better for strictures less than 1 cm in length.<sup>45</sup>

In a pediatric study of 58 patients, EIT was successful in remediating the stricture in 76% of patients with 2 year follow-up.<sup>94</sup> In subgroup analysis of patients who met criteria for a refractory stricture, EIT was successful in 61% (N = 36) of patients. This same study reported a perforation rate of 2.3%. As EIT has a higher adverse event rate than balloon dilation, it should be performed by a highly skilled endoscopist who has access to fluoroscopy and surgical backup at the time of the procedure to recognize an adverse event.

#### Esophageal Perforation or Leak

Esophageal perforation or leak is a potentially life-threatening problem if not quickly diagnosed and treated appropriately (**Fig. 5**). The rate of developing an esophageal anastomotic leak after surgical EA repair has been reported to range from 11% to 16%.<sup>95</sup> In addition, esophageal perforation may occur after esophageal dilation or another endoscopic therapeutic intervention at a stricture. In a systematic review with pooled analysis of 5 pediatric studies comprising 139 patients and 401 dilations, the perforation rate was 1.8%.<sup>53,71</sup> A large single-center pediatric study of 284 patients with 1384 dilations reported an esophageal perforation rate of 1.6% for balloon dilation. Of note, steroid injection in combination with dilation had no statistically significant increase in perforations or leaks in children includes making the patient nil per os, intravenous broad-spectrum antibiotics, and esophageal decompression with the placement of a nasoesophageal tube to low wall suction. External wound drainage with a chest tube is considered in the setting of a large fluid collection in the chest.

Esophageal stenting has been shown to be effective in adult patients with esophageal perforations and has become a first-line treatment, with a reported clinical success rate of 85% with a mean stent duration time of 6 to 8 weeks.<sup>96</sup> In pediatrics, the use of esophageal stents to treat esophageal leaks has a reported success rate from 64% to 100%.<sup>97-100</sup> The median number of days that stents were left in situ in the pediatric studies ranged from 8 to 36 days with the longer duration of stent time being associated with higher success.<sup>97-100</sup> In our experience, esophageal stents

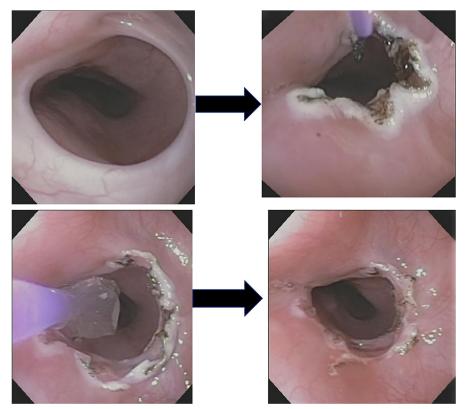

Fig. 4. Endoscopic incisional therapy involves incising the thickened scar bands of the stricture using electrocautery. After incisions are created, a balloon dilation is performed.

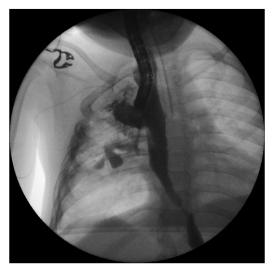

**Fig. 5.** A fluoroscopic image confirming extravasation of radiopaque contrast outside the lumen of the esophagus, consistent with esophageal leak.

Downloaded for Anonymous User (n/a) at Harvard University from ClinicalKey.com by Elsevier on January 06, 2024. For personal use only. No other uses without permission. Copyright ©2024. Elsevier Inc. All rights reserved.



**Fig. 6.** A custom assembled endoscopic vacuum-assisted closure (EVAC) device to be placed in the esophageal lumen at a site of leak or perforation.

also have drawbacks, especially in children with a surgically repaired esophagus, as in the EA population. Esophageal stents may lead to local pressure necrosis of the esophagus, which may worsen the existing esophageal perforation and may lead to erosion into surrounding structures such as the airway and major blood vessels. Last, stenting does not facilitate drainage of the fluid collection around the esophagus and can in fact trap infection in the chest; thus, stents may facilitate abscess formation unless external drainage with a chest tube is initiated at the time of stent placement.<sup>29</sup>

EVAC is an adaptation of traditional vacuum-assisted closure devices (**Fig. 6**). It is based on the principles of negative pressure wound therapy, which stimulates wound healing by removal of fluid from the perforation site, source control for infection, reduction of tissue edema, and promotion of blood flow to the area stimulating granulation tissue formation.<sup>101</sup> In a pediatric study of 17 patients with EA who underwent EVAC therapy for esophageal perforation secondary to either postsurgical anastomotic leak or endoscopic therapy, the success rate of EVAC to seal all esophageal perforations was 88%.<sup>29</sup> The success rate was similar in both subgroups (surgical anastomotic leaks at 88% [7/8] and endoscopic therapy leaks at 89% [8/9]), with a median duration of EVAC treatment of 8 days. This same study compared EVAC with a cohort of esophageal perorations treated with esophageal stents (n = 24) and found a statistically significant difference in favor of EVAC in sealing surgical anastomotic perforations (P = 0.032); however, there was no statistical difference in sealing endoscopic therapy perforations (P = 0.360).

#### Endoscopic Surveillance for Mucosal Pathology

Long-term, patients with EA are at increased risk of esophagitis. Historically, most esophagitis in this population has been attributed to acid reflux; in recent years, increased attention has been paid to higher rates of allergic eosinophilic esophagitis in EA patients as well.<sup>102,103</sup> Dysmotility with poor esophageal clearance is also a likely contributor to long-term risk of esophageal mucosal pathology.<sup>104,105</sup> In the setting of higher rates of chronic esophageal inflammation and injury, individuals with EA have been noted to be at significantly higher risk of the precancerous condition Barrett's esophagus compared with the general population.<sup>50,104,106</sup> Chronic inflammation may also contribute to dysphagia and stricturing.

Chronic acid suppressive therapy is commonly prescribed and has been linked to lower odds of abnormal esophageal biopsy,<sup>107</sup> though optimal duration of treatment is uncertain and esophageal inflammation remains common even in those on acid suppression.<sup>107</sup> Thus, consensus guidelines advocate for endoscopic surveillance with multiple levels of esophageal biopsies, even in asymptomatic patients on acid suppression, to proactively monitor for esophagitis before its late complications such as Barrett's esophagus develop.<sup>50</sup> However, the optimal interval for surveillance has not been defined.<sup>50</sup> Current recommendations advocate for at least three

endoscopies in childhood: one after stopping Proton Pump Inhibitior (PPI) therapy, one before age 10 years, and one on transition to adulthood.<sup>50</sup> In the authors' experience, this approach to surveillance may lead to delayed diagnosis of important pathology as the rate of endoscopic pathology in this patient population is high. Indeed, the authors have identified erosive esophagitis in 6% of patients and high rates of significant histologic esophagitis (>15 eosinophils/high-powered field) in over 25% of endoscopies as well as biopsy-confirmed Barrett's esophagus in patients as young as 5 years old, despite nearly 90% of endoscopies being performed on chronic acid suppressive therapy.<sup>107</sup>

Thus, the authors' current practice is to perform surveillance endoscopy every 1 to 3 years throughout childhood, with more frequent follow-up for patients with significant or refractory esophagitis, Barrett's esophagus, or other pathology; our initial surveillance endoscopy is performed around approximately 1 year after the surgical creation of the esophageal anastomosis.

## SUMMARY

Dilation remains the first-line treatment for many types of esophageal strictures including anastomotic strictures that can develop after repair of EA. Adjunctive therapies such as ISI, mitomycin C application, stenting, and incisional therapy may be useful in treating strictures that do not adequately respond to dilation alone. CESs require special consideration and potentially referral to a center of expertise given the high risk of complications with all forms of endoscopic therapy. Dilation alone may be less effective in treating some congenital strictures and may be associated with relatively high rates of perforation. Esophageal perforations can often be managed via endoscopic means with stenting or EVAC devices. Rates of mucosal pathology in children with congenital esophageal defects are high, and routine endoscopic surveillance is warranted to prevent long-term complications of uncontrolled inflammation.

# **CLINICS CARE POINTS**

- When performing dilation, the endoscopist should perform visual inspection to determine the degree of mucosal disruption. Some degree of mucosal disruption is expected and even desired in treating most strictures, though excessive or asymmetric mucosal disruption increases the risk of perforation.
- The use of real-time fluoroscopy during dilation allows the endoscopist to assess for obliteration of a radiographic "waist," which can aid in assessing anastomotic stricture response to dilation.
- In contrast, obliteration of the radiographic waist should not be the sole endpoint goal of a dilation session of a CES, which is high risk for perforation. CESs should be visually inspected frequently during the endoscopy session to assess for any evolving asymmetry in mucosal disruption that may indicate a region at risk for perforation should more aggressive dilation diameters be attempted.
- Asymmetric strictures often benefit from endoscopic incisional therapy to create select weakened points in the thicker scar bands to then more evenly spread the dilation force around the circumference of the stricture. Incisional therapy should only be attempted by a skilled endoscopist with appropriate backup plan in case of perforation (including availability of surgical backup, an intensive care unit bed, and an ability to place an endoscopic vacuum-assisted closure device or stent).
- Intralesional steroid injection may be performed in four quadrants around a stricture or can be focused in areas of apparent thickened scar tissue.

- Endoscopic treatment of esophageal perforation should be accompanied by medical management to address microbial contamination of the extraluminal space and should include broad spectrum intravenous antibiotics. In cases of persistent fevers or clinical deterioration, the addition of antifungal therapy should be considered.
- Surveillance endoscopy should be periodically performed in patients with history of EA, even if asymptomatic, as symptoms do not predict the presence of abnormal findings.

#### CONFLICTS OF INTEREST

The authors have no conflicts of interest or funding sources to disclose.

#### REFERENCES

- Shaw-Smith C. Oesophageal atresia, tracheo-oesophageal fistula, and the VAC-TERL association: review of genetics and epidemiology. J Med Genet 2006; 43(7):545–54.
- 2. Pinheiro PFM, e Silva ACS, Pereira RM. Current knowledge on esophageal atresia. World J Gastroenterol 2012;18(28):3662–72.
- Sistonen SJ, Pakarinen MP, Rintala RJ. Long-term results of esophageal atresia: Helsinki experience and review of literature. Pediatr Surg Int 2011;27(11): 1141–9.
- Wang B, Tashiro J, Allan BJ, et al. A nationwide analysis of clinical outcomes among newborns with esophageal atresia and tracheoesophageal fistulas in the United States. J Surg Res 2014;190(2):604–12.
- Sfeir R, Bonnard A, Khen-Dunlop N, et al. Esophageal atresia: data from a national cohort. J Pediatr Surg 2013;48(8). https://doi.org/10.1016/j.jpedsurg. 2013.03.075.
- Evanovich DM, Wang JT, Zendejas B, et al. From the ground up: esophageal atresia types, disease severity stratification and survival rates at a single institution. Front Surg 2022;9:799052.
- Pedersen RN, Calzolari E, Husby S, et al. Oesophageal atresia: prevalence, prenatal diagnosis and associated anomalies in 23 European regions. Arch Dis Child 2012;97(3). https://doi.org/10.1136/archdischild-2011-300597.
- 8. Ein SH, Stringer DA, Stephens CA, et al. Recurrent tracheoesophageal fistulas seventeen-year review. J Pediatr Surg 1983;18(4):436–41.
- Yasuda JL, Staffa SJ, Ngo PD, et al. Comparison of detection methods for tracheoesophageal fistulae with a novel method: capnography with CO2 insufflation. J Pediatr Gastroenterol Nutr 2020. https://doi.org/10.1097/MPG. 00000000002647.
- Lenz CJ, Bick BL, Katzka D, et al. Esophagorespiratory fistulas: survival and outcomes of treatment. J Clin Gastroenterol 2018;52(2):131–6.
- Nazir Z, Khan MAM, Qamar J. Recurrent and acquired tracheoesophageal fistulae (TEF)-Minimally invasive management. J Pediatr Surg 2017;52(10): 1688–90.
- 12. Richter GT, Ryckman F, Brown RL, et al. Endoscopic management of recurrent tracheoesophageal fistula. J Pediatr Surg 2008;43(1):238–45.
- Meier JD, Sulman CG, Almond PS, et al. Endoscopic management of recurrent congenital tracheoesophageal fistula: a review of techniques and results. Int J Pediatr Otorhinolaryngol 2007;71(5):691–7.

Downloaded for Anonymous User (n/a) at Harvard University from ClinicalKey.com by Elsevier on January 06, 2024. For personal use only. No other uses without permission. Copyright ©2024. Elsevier Inc. All rights reserved.

- Michaud L, Coutenier F, Podevin G, et al. Characteristics and management of congenital esophageal stenosis: Findings from a multicenter study. Orphanet J Rare Dis 2013. https://doi.org/10.1186/1750-1172-8-186.
- Kawahara H, Imura K, Yagi M, et al. Clinical characteristics of congenital esophageal stenosis distal to associated esophageal atresia. Surgery 2001. https:// doi.org/10.1067/msy.2001.109064.
- Mccann F, Michaud L, Aspirot A, et al. Congenital esophageal stenosis associated with esophageal atresia. Dis Esophagus 2015. https://doi.org/10.1111/ dote.12176.
- 17. Romeo E, Foschia F, De Angelis P, et al. Endoscopic management of congenital esophageal stenosis. J Pediatr Surg 2011. https://doi.org/10.1016/j.jpedsurg. 2011.02.010.
- 18. Nihoul-Fékété C, DeBacker A, Lortat-Jacob S, et al. Congenital esophageal stenosis: a review of 20 cases. Pediatr Surg Int 1987;2(2):86–92.
- Amae S, Nio M, Kamiyama T, et al. Clinical characteristics and management of congenital esophageal stenosis: A report on 14 cases. J Pediatr Surg 2003. https://doi.org/10.1053/jpsu.2003.50123.
- Suzuhigashi M, Kaji T, Noguchi H, et al. Current characteristics and management of congenital esophageal stenosis: 40 consecutive cases from a multicenter study in the Kyushu area of Japan. Pediatr Surg Int 2017;33(10):1035–40.
- Yeung CK, Spitz L, Brereton RJ, et al. Congenital esophageal stenosis due to tracheobronchial remnants: A rare but important association with esophageal atresia. J Pediatr Surg 1992;27(7):852–5.
- 22. Neilson BIR, Croitoru DP, Guttman FM, et al. Distal congenital esophageal esophageal. J Pediatr Sur 1991;26(4):478–82.
- Bocus P, Realdon S, Eloubeidi MA, et al. High-frequency miniprobes and 3dimensional EUS for preoperative evaluation of the etiology of congenital esophageal stenosis in children (with video). Gastrointest Endosc 2011;74(1):204–7.
- 24. Kouchi BK, Yoshida H, Matsunaga T, et al. Endosonographic Evaluation in Two Children With. J Pediatr Surg 2002;37(6):934–6.
- 25. Quiros J, Hirose S, Patino M, et al. Esophageal tracheobronchial remnant , endoscopic ultrasound diagnosis, and surgical management. J Pediatr Gastroenterol Nutr 2013;56(3):31826.
- Terui K, Saito T, Mitsunaga T, et al. Endoscopic management for congenital esophageal stenosis: a systematic review. World J Gastrointest Endosc 2015. https://doi.org/10.4253/wjge.v7.i3.183.
- Takamizawa S, Tsugawa C, Mouri N, et al. Congenital esophageal stenosis: therapeutic strategy based on etiology. J Pediatr Surg 2002. https://doi.org/10.1053/ jpsu.2002.30254.
- Yasuda JL, Staffa SJ, Clark SJ, et al. Endoscopic incisional therapy and other novel strategies for effective treatment of congenital esophageal stenosis. J Pediatr Surg 2020. https://doi.org/10.1016/j.jpedsurg.2020.01.013.
- Manfredi MA, Clark SJ, Staffa SJ, et al. Endoscopic esophageal vacuum therapy: a novel therapy for esophageal perforations in pediatric patients. J Pediatr Gastroenterol Nutr 2018. https://doi.org/10.1097/MPG. 000000000002073.
- Laukoetter MG, Mennigen R, Neumann PA, et al. Successful closure of defects in the upper gastrointestinal tract by endoscopic vacuum therapy (EVT): a prospective cohort study. Surg Endosc Other Interv Tech 2017;31(6):2687–96.

Downloaded for Anonymous User (n/a) at Harvard University from ClinicalKey.com by Elsevier on January 06, 2024. For personal use only. No other uses without permission. Copyright ©2024. Elsevier Inc. All rights reserved.

- Newton NJ, Sharrock A, Rickard R, et al. Systematic review of the use of endoluminal topical negative pressure in oesophageal leaks and perforations. Dis Esophagus 2017;30(3):1–5.
- **32.** Schniewind B, Schafmayer C, Voehrs G, et al. Endoscopic endoluminal vacuum therapy is superior to other regimens in managing anastomotic leakage after esophagectomy: A comparative retrospective study. Surg Endosc Other Interv Tech 2013;27(10):3883–90.
- **33.** Manfredi MA, Clark SJ, Medford S, et al. Endoscopic electrocautery incisional therapy as a treatment for refractory benign pediatric esophageal strictures. J Pediatr Gastroenterol Nutr 2018;67(4):464–8.
- 34. Doillon CJ, Dunn MG, Bender E, et al. Collagen fiber formation in repair tissue: development of strength and toughness. Coll Relat Res 1985;5(6):481–92.
- Baird R, Laberge JM, Lévesque D. Anastomotic stricture after esophageal atresia repair: a critical review of recent literature. Eur J Pediatr Surg 2013; 23(3). https://doi.org/10.1055/s-0033-1347917.
- 36. Rintala RJ, Pakarinen MP. Long-term outcome of esophageal anastomosis. Eur J Pediatr Surg 2013;23(3). https://doi.org/10.1055/s-0033-1347912.
- Lévesque D, Baird R, Laberge JM. Refractory strictures post-esophageal atresia repair: What are the alternatives? Dis Esophagus 2013;26(4). https:// doi.org/10.1111/dote.12047.
- Engum SA, Grosfeld JL, West KW, et al. Analysis of morbidity and mortality in 227 cases of esophageal atresia and/or tracheoesophageal fistula over two decades. Arch Surg 1995;130(5):502–8 [discussion: 508-9. http://www.ncbi.nlm. nih.gov/pubmed/7748088.
- **39.** Koivusalo AI, Pakarinen MP, Rintala RJ. Modern outcomes of oesophageal atresia: single centre experience over the last twenty years. J Pediatr Surg 2013;48(2):297–303.
- Lal DR, Gadepalli SK, Downard CD, et al. Perioperative management and outcomes of esophageal atresia and tracheoesophageal fistula. J Pediatr Surg 2017;52(8). https://doi.org/10.1016/j.jpedsurg.2016.11.046.
- 41. Achildi O, Grewal H. Congenital anomalies of the esophagus. Otolaryngol Clin North Am 2007;40(1). https://doi.org/10.1016/j.otc.2006.10.010.
- 42. Kunisaki SM, Foker JE. Surgical advances in the fetus and neonate. esophageal atresia. Clin Perinatol 2012;39(2). https://doi.org/10.1016/j.clp.2012.04.007.
- Krishnan U, Mousa H, Dall'Oglio L, et al. ESPGHAN-NASPGHAN guidelines for the evaluation and treatment of gastrointestinal and nutritional complications in children with esophageal atresia-tracheoesophageal fistula. J Pediatr Gastroenterol Nutr 2016;63(5). https://doi.org/10.1097/MPG.000000000001401.
- 44. Shahein AR, Krasaelap A, Ng K, et al. Esophageal dilation in children: a state of the art review. J Pediatr Gastroenterol Nutr 2022. https://doi.org/10.1097/MPG. 00000000003614.
- Manfredi MA. Endoscopic management of anastomotic esophageal strictures secondary to esophageal atresia. Gastrointest Endosc Clin N Am 2016;26(1). https://doi.org/10.1016/j.giec.2015.09.002.
- Hernandez LV, Jacobson JW, Harris MS, et al. Comparison among the perforation rates of Maloney, balloon, and savary dilation of esophageal strictures. Gastrointest Endosc 2000;51(4 Pt 1):460–2. https://doi.org/10.1016/s0016-5107(00) 70448-2.
- Lew RJ, Kochman ML. A review of endoscopic methods of esophageal dilation. J Clin Gastroenterol 2002;35(2). https://doi.org/10.1097/00004836-200208000-00001.

Downloaded for Anonymous User (n/a) at Harvard University from ClinicalKey.com by Elsevier on January 06, 2024. For personal use only. No other uses without permission. Copyright ©2024. Elsevier Inc. All rights reserved.

- Abele JE. The physics of esophageal dilatation. Hepatogastroenterology 1992; 39(6):486–9.
- 49. Tokar JL, Barth B, Banarjee S, et al. Tools for endoscopic stricture dilation. Gastrointest Endosc 2013;78(3). https://doi.org/10.1016/j.gie.2013.04.170.
- Krishnan U, Mousa H, Dall'Oglio L, et al. ESPGHAN-NASPGHAN guidelines for the evaluation and treatment of gastrointestinal and nutritional complications in children with esophageal atresia-tracheoesophageal fistula. J Pediatr Gastroenterol Nutr 2016;63(5):550–70. https://doi.org/10.1097/MPG.000000000001401.
- 51. Siersema PD, de Wijkerslooth LR. Dilation of refractory benign esophageal strictures. Gastrointest Endosc 2009;70(5):1000–12.
- 52. Grooteman KV, Wong Kee, Song LM, Vleggaar FP, et al. Non-adherence to the rule of 3 does not increase the risk of adverse events in esophageal dilation. Gastrointest Endosc 2017;85(2):332–7.e1.
- **53.** Clark SJ, Staffa SJ, Ngo PD, et al. Rules are meant to be broken: examining the "rule of 3" for esophageal dilations in pediatric stricture patients. J Pediatr Gastroenterol Nutr 2020;71(1):e1–5.
- Yasuda JL, Ngo PD, Staffa SJ, et al. Commentary on "break the rule of three: critical thoughts from a tertiary care experience with bougie dilators. J Pediatr Gastroenterol Nutr 2021;72(1). https://doi.org/10.1097/MPG. 00000000002970.
- 55. Wallner O, Wallner B. Balloon dilation of benign esophageal rings or strictures: a randomized clinical trial comparing two different inflation times. Dis Esophagus 2014;27(2). https://doi.org/10.1111/dote.12080.
- Saeed ZA, Winchester CB, Ferro PS, et al. Prospective randomized comparison of polyvinyl bougies and through-the-scope balloons for dilation of peptic strictures of the esophagus. Gastrointest Endosc 1995;41(3). https://doi.org/10. 1016/S0016-5107(95)70336-5.
- Scolapio JS, Pasha TM, Gostout CJ, et al. A randomized prospective study comparing rigid to balloon dilators for benign esophageal strictures and rings. Gastrointest Endosc 1999;50(1). https://doi.org/10.1016/S0016-5107(99) 70337-8.
- 58. Cox JG, Winter RK, Maslin SC, et al. Balloon or bougie for dilatation of benign esophageal stricture? Dig Dis Sci 1994;39(4):776–81.
- Chiu Y-C, Hsu C-C, Chiu K-W, et al. Factors influencing clinical applications of endoscopic balloon dilation for benign esophageal strictures. Endoscopy 2004;36(7):595–600.
- Jayakrishnan VK, Wilkinson AG. Treatment of oesophageal strictures in children: a comparison of fluoroscopically guided balloon dilatation with surgical bouginage. Pediatr Radiol 2001;31(2). https://doi.org/10.1007/s002470000368.
- Mark JA, Anderson BT, Pan Z, et al. Comparative analysis of adverse events after esophageal balloon and bougie dilations in children. J Pediatr Gastroenterol Nutr 2019;68(5):630–4.
- Kochman ML, McClave SA, Boyce HW. The refractory and the recurrent esophageal stricture: A definition [5]. Gastrointest Endosc 2005;62(3). https://doi.org/ 10.1016/j.gie.2005.04.050.
- O'Donnell JEM, Purcell M, Mousa H, et al. Clinician knowledge of societal guidelines on management of gastrointestinal complications in esophageal atresia. J Pediatr Gastroenterol Nutr 2021;72(2):232–8.
- van Boeckel PGA, Siersema PD. Refractory esophageal strictures: what to do when dilation fails. Curr Treat Options Gastroenterol 2015;13(1). https://doi. org/10.1007/s11938-014-0043-6.

Downloaded for Anonymous User (n/a) at Harvard University from ClinicalKey.com by Elsevier on January 06, 2024. For personal use only. No other uses without permission. Copyright ©2024. Elsevier Inc. All rights reserved.

- Ramage JI, Rumalla A, Baron TH, et al. A prospective, randomized, doubleblind, placebo-controlled trial of endoscopic steroid injection therapy for recalcitrant esophageal peptic strictures. Am J Gastroenterol 2005;100(11). https:// doi.org/10.1111/j.1572-0241.2005.00331.x.
- Kochhar R, Makharia GK. Usefulness of intralesional triamcinolone in treatment of benign esophageal strictures. Gastrointest Endosc 2002;56(6). https://doi. org/10.1016/S0016-5107(02)70355-6.
- Kochhar R, Ray JD, Sriram PV, et al. Intralesional steroids augment the effects of endoscopic dilation in corrosive esophageal strictures. Gastrointest Endosc 1999;49(4 Pt 1):509–13. Available at: http://www.ncbi.nlm.nih.gov/pubmed/ 10202068.
- Miyashita M, Onda M, Okawa K, et al. Endoscopic dexamethasone injection following balloon dilatation of anastomotic stricture after esophagogastrostomy. Am J Surg 1997;174(4). https://doi.org/10.1016/S0002-9610(97)00116-5.
- 69. Gandhi RP, Cooper A, Barlow BA. Successful management of esophageal strictures without resection or replacement. J Pediatr Surg 1989;24(8):745–50. Available at: http://www.ncbi.nlm.nih.gov/pubmed/2769540.
- Hirdes MMC, van Hooft JE, Koornstra JJ, et al. Endoscopic corticosteroid injections do not reduce dysphagia after endoscopic dilation therapy in patients with benign esophagogastric anastomotic strictures. Clin Gastroenterol Hepatol 2013;11(7). https://doi.org/10.1016/j.cgh.2013.01.016.
- Ngo PD, Kamran A, Clark SJ, et al. Intralesional Steroid Injection therapy for esophageal anastomotic stricture following esophageal atresia repair. J Pediatr Gastroenterol Nutr 2019. https://doi.org/10.1097/MPG. 00000000002562.
- Uhlen S, Fayoux P, Vachin F, et al. Mitomycin C: an alternative conservative treatment for refractory esophageal stricture in children? Endoscopy 2006;38(4): 404–7. https://doi.org/10.1055/s-2006-925054.
- Spier BJ, Sawma VA, Gopal DV, et al. Intralesional mitomycin C: successful treatment for benign recalcitrant esophageal stricture. Gastrointest Endosc 2009;69(1):152–3 [discussion: 153].
- 74. Bakken JC, Song LMWK, Groen PC De, et al. Use of a fully covered selfexpandable metal stent for the treatment of benign esophageal diseases. Gastrointest Endosc 2010;72(4). https://doi.org/10.1016/j.gie.2010.06.028.
- Chung J, Connolly B, Langer J, et al. Fluoroscopy-guided Topical Application of Mitomycin-C in a Case of Refractory Esophageal Stricture. J Vasc Interv Radiol 2010;21(1). https://doi.org/10.1016/j.jvir.2009.09.016.
- Rosseneu S, Afzal N, Yerushalmi B, et al. Topical application of mitomycin-C in oesophageal strictures. J Pediatr Gastroenterol Nutr 2007;44(3). https://doi.org/ 10.1097/MPG.0b013e31802c6e45.
- 77. Berger M, Ure B, Lacher M. Mitomycin C in the therapy of recurrent esophageal strictures: hype or hope? Eur J Pediatr Surg 2012;22(2):109–16.
- Ley D, Bridenne M, Gottrand F, et al. Efficacy and safety of the local application of mitomycin C to recurrent esophageal strictures in children. J Pediatr Gastroenterol Nutr 2019;69(5). https://doi.org/10.1097/MPG.00000000002445.
- Chapuy L, Pomerleau M, Faure C. Topical mitomycin-C application in recurrent esophageal strictures after surgical repair of esophageal atresia. J Pediatr Gastroenterol Nutr 2014;59(5). https://doi.org/10.1097/MPG.00000000000352.
- El-Asmar KM, Hassan MA, Abdelkader HM, et al. Topical mitomycin C can effectively alleviate dysphagia in children with long-segment caustic esophageal strictures. Dis Esophagus 2015;28(5). https://doi.org/10.1111/dote.12218.

Downloaded for Anonymous User (n/a) at Harvard University from ClinicalKey.com by Elsevier on January 06, 2024. For personal use only. No other uses without permission. Copyright ©2024. Elsevier Inc. All rights reserved.

- Sweed AS, Fawaz SA, Ezzat WF, et al. A prospective controlled study to assess the use of mitomycin C in improving the results of esophageal dilatation in post corrosive esophageal stricture in children. Int J Pediatr Otorhinolaryngol 2015; 79(1). https://doi.org/10.1016/j.ijporl.2014.10.024.
- Ghobrial CM, Eskander AE. Prospective study of the effect of topical application of Mitomycin C in refractory pediatric caustic esophageal strictures. Surg Endosc 2018;32(12). https://doi.org/10.1007/s00464-018-6253-6.
- Flor MM, Ribeiro IB, Moura DTH De, et al. Efficacy of endoscopic topical mitomycin c application in caustic esophageal strictures in the pediatric population: A systematic review and meta-analysis of randomized controlled trials. Arq Gastroenterol 2021;58(2). https://doi.org/10.1590/S0004-2803.202100000-38.
- Michaud L, Gottrand F. Anastomotic strictures: conservative treatment. J Pediatr Gastroenterol Nutr 2011;52(SUPPL. 1). https://doi.org/10.1097/MPG. 0b013e3182105ad1.
- Lo A, Baird R, Angelis P De, et al. Arterioesophageal fistula after stenting for esophageal atresia. J Pediatr Gastroenterol Nutr 2013;56(5). https://doi.org/ 10.1097/MPG.0b013e31824ffd7f.
- Best C, Sudel B, Foker JE, et al. Esophageal stenting in children: indications, application, effectiveness, and complications. Gastrointest Endosc 2009; 70(6). https://doi.org/10.1016/j.gie.2009.07.022.
- Broto J, Asensio M, Vernet JM. Results of a new technique in the treatment of severe esophageal stenosis in children: poliflex stents. J Pediatr Gastroenterol Nutr 2003;37(2):203–6. Available at: http://www.ncbi.nlm.nih.gov/pubmed/ 12883312.
- Zhang C, Yu JM, Fan GP, et al. The use of a retrievable self-expanding stent in treating childhood benign esophageal strictures. J Pediatr Surg 2005;40(3): 501–4.
- Fallon BP, Overman RE, Geiger JD, et al. Efficacy and risk profile of selfexpandable stents in the management of pediatric esophageal pathology. J Pediatr Surg 2019;54(6). https://doi.org/10.1016/j.jpedsurg.2019.02.025.
- Tandon S, Burnand KM, Coppi P De, et al. Self-expanding esophageal stents for the management of benign refractory esophageal strictures in children: a systematic review and review of outcomes at a single center. J Pediatr Surg 2019;54(12). https://doi.org/10.1016/j.jpedsurg.2019.08.041.
- Baghdadi O, Yasuda J, Staffa S, et al. Predictors and outcomes of fully covered stent treatment for anastomotic esophageal strictures in esophageal atresia. J Pediatr Gastroenterol Nutr 2022;74(2). https://doi.org/10.1097/MPG. 000000000003330.
- Slater BJ, Pimpalwar A, Wesson D, et al. Esophageal stents in children: bridge to surgical repair. Indian J Radiol Imaging 2018;28(2). https://doi.org/10.4103/ ijri.IJRI\_313\_17.
- van Halsema EE. Clinical outcomes of self-expandable stent placement for benign esophageal diseases: a pooled analysis of the literature. World J Gastrointest Endosc 2015;7(2). https://doi.org/10.4253/wjge.v7.i2.135.
- Manfredi MA, Clark SJ, Medford S, et al. Endoscopic electrocautery incisional therapy as a treatment for refractory benign pediatric esophageal strictures. J Pediatr Gastroenterol Nutr 2018. https://doi.org/10.1097/MPG. 00000000002008.
- **95.** Zimmer J, Eaton S, Murchison LE, et al. State of play: eight decades of surgery for esophageal atresia. Eur J Pediatr Surg 2019;29(1):39–48.

Downloaded for Anonymous User (n/a) at Harvard University from ClinicalKey.com by Elsevier on January 06, 2024. For personal use only. No other uses without permission. Copyright ©2024. Elsevier Inc. All rights reserved.

- **96.** van Boeckel PGA, Sijbring A, Vleggaar FP, et al. Systematic review: temporary stent placement for benign rupture or anastomotic leak of the oesophagus. Aliment Pharmacol Ther 2011;33(12):1292–301.
- **97.** Rollins MD, Barnhart DC. Treatment of persistent esophageal leaks in children with removable, covered stents. J Pediatr Surg 2012;47(10):1843–7.
- Manfredi MA, Jennings RW, Anjum MW, et al. Externally removable stents in the treatment of benign recalcitrant strictures and esophageal perforations in pediatric patients with esophageal atresia. Gastrointest Endosc 2014;80(2):246–52.
- **99.** Lange B, Demirakca S, Kähler G, et al. Experience with fully covered selfexpandable metal stents for esophageal leakage in children. Klin Padiatr 2020;232(1):13–9.
- 100. Chauvet C, Bonnard A, Mosca A, et al. Postsurgical perforation of the esophagus can be treated using a fully covered stent in children. J Pediatr Gastroenterol Nutr 2017;64(2):e38–43.
- 101. Huang C, Leavitt T, Bayer LR, et al. Effect of negative pressure wound therapy on wound healing. Curr Probl Surg 2014;51(7):301–31.
- **102.** Dhaliwal J, Tobias V, Sugo E, et al. Eosinophilic esophagitis in children with esophageal atresia. Dis Esophagus 2014;27(4):340–7.
- Krishnan U. Eosinophilic esophagitis in esophageal atresia. Front Pediatr 2019; 7:497.
- 104. Sistonen SJ, Koivusalo A, Nieminen U, et al. Esophageal morbidity and function in adults with repaired esophageal atresia with tracheoesophageal fistula: A population-based long-term follow-up. Ann Surg 2010;251(6):1167–73.
- 105. Yasuda JL, Staffa SJ, Nurko S, et al. Pharmacogenomics fail to explain proton pump inhibitor refractory esophagitis in pediatric esophageal atresia. Neuro-gastroenterol Motil 2022;34(1):e14217.
- **106.** Taylor ACF, Breen KJ, Auldist A, et al. Gastroesophageal reflux and related pathology in adults who were born with esophageal atresia: a long-term follow-up study. Clin Gastroenterol Hepatol 2007;5(6):702–6.
- 107. Yasuda JL, Clark SJ, Staffa SJ, et al. Esophagitis in pediatric esophageal atresia: acid may not always be the issue. J Pediatr Gastroenterol Nutr 2019; 69(2):163–70.